

Association between Multiple Sclerosis and Cystic Structures in Cerebrospinal Fluid

Ø. Brorson, S.-H. Brorson, T.-H. Henriksen, P.R. Skogen, R.Schøyen

Abstract

Background: The aim of the study was to search for infectious agents in the cerebrospinal fluid (CSF) of patients with multiple sclerosis (MS).

Patients and Methods: CSF from ten patients with the diagnosis relapsing remitting MS and from five controls without MS were examined by transmission electron microscopy (TEM), dark field microscopy (DF), interference contrast microscopy (ICM) and UV-microscopic examination of acridine orange staining (AO). All CSF samples from patients and controls were cultured.

Results: Cystic structures were observed in CSF of all ten patients by AO and TEM. DF revealed eight cyst-positive patients out of nine. One of five control persons had such structures in the CSF; this person had suffered from erythema migrans. Spirochete or rod-like structures emerged after culturing two of the MS patient CSF samples and these structures could be propagated.

Conclusion: A significant association of CSF cysts and MS was identified in this small study among residents in a coastal area of southern Norway. The cysts could be of spirochetal origin. Our study may encourage other researchers to study larger patient groups.

Key Words

Spirochetes · Multiple sclerosis · Cerebrospinal fluid · CNS · Electron microscopy

Infection 2001; 29: 315–319
DOI 10.1007/s15010-001-9144-y

Introduction

Multiple Sclerosis (MS) is a serious disease attacking the nervous system, and many hypotheses have been suggested to reveal the cause of the disease. The etiologic agent responsible for the development of MS has not yet been discovered, but MS has been suggested to be triggered by various viral infections, e.g. human herpesvirus 6, rubella, measles, and by *Chlamydia pneumoniae* [1–3]. Autoimmune disorders have also been proposed as the cause of the disease [4], but no definite verification is given. From 1909 un-

til the 1950s many researchers considered MS to have a spirochetal origin because of its similarity to other spirochetal diseases [5]. Steiner [6] observed *Spirochaeta myelophthora* in brain lesions from autopsied MS patients in the 1950s. When Adams et al. [7] inoculated Macacus rhesus monkeys with material from cases of disseminated sclerosis, spirochetes were observed in the ventricular fluid after some months. MS has also been proposed to be caused by an oral spirochete [8, 9].

As the course of the disease was apparently not altered by antibiotics and observations of spirochetes in brains of MS patients could only be evidenced in a few case records, this view was eventually abandoned. However, when entering into the CNS, microorganisms can undergo extensive structural, antigenic and metabolic changes which prevent them from being recognized by serology and other diagnostic test methods [10]. These changes could also protect them from the immune system and reduce the effect of antibiotics.

We recently observed that transformation of the spirochete *Borrelia burgdorferi* to cystic forms occurs invariably and rapidly after incubation in CSF and that they can reconvert to spirochetes if the conditions become favorable [11]. Using light microscopy and transmission electron microscopy (TEM), we identified morphologically similar cysts in the CSF of one MS patient who had been treated for 4 months with intravenous ceftriaxone (unpublished observations). Therefore, we performed this small controlled study to examine if cystic structures are more commonly found in the CSF of MS patients than in control individuals.

Ø. Brorson, T.-H. Henriksen, R.Schøyen

Dept. of Microbiology, Vestfold Sentralsykehus, N-3116 Tønsberg, Norway

S.-H. Brorson (corresponding author)

Dept. of Pathology, Ullevål University Hospital, N-0407 Oslo, Norway:

Phone: (+47/22) 11-8935, Fax: -8239, e-mail: xyzshb@altavista.net

P.R. Skogen

Dept. of Neurology, Vestfold Sentralsykehus, N-3116 Tønsberg, Norway

Received: November 30, 1999; Revision accepted: August 28, 2001

Patients and Methods

Patients

Ten patients were studied. Clinically, all of them had definite relapsing remitting MS according to Poser's criteria [12]. All patients stayed in hospital for prednisolone (parenteral) or beta-interferon (intramuscular) treatment. They had been treated in this way for a few days before CSF puncture and blood sampling. The age ranged from 34-53 years, with a mean of 44.4 years. Five males and five females participated. The duration of the disease was in the range of 2-23 years, mean 10.4 years.

Controls

The control group consisted of five persons with the diagnosis of suspected ischialgia. These persons stayed in the hospital for a definite diagnosis. The age ranged from 38-63 years, with a mean of 52 years. Three males and two females participated. One of these persons had had erythema migrans - a disease caused by the spirochete *B. burgdorferi*. We performed all laboratory tests on the CSF from this person to see the test results in a patient with this spirochetal disease. However, he was excluded from the statistics.

All spinal punctures and blood collections were performed between February and July 1998 at the Department of Neurology, Vestfold Sentralsykehus, Tønsberg, Norway. Serum and CSF were stored in a refrigerator at 4 °C, examined within 1 week and then maintained at -70 °C.

The examinations were performed as blind studies as the observers did not know whether the sample was from the patient group or the control group.

Ethics

All participants were told about eventual adverse effects of the spinal puncture, and they signed a consent form in accordance with the advisory board of the regional ethical commission.

Culturing

4 ml CSF was centrifuged at 6,000g for 30 min and 0.1 ml was transferred to 4 ml BSK-H medium (Sigma no. B3528; Sigma, St. Louis, MO, USA). BSK-H medium consists of several amino acids, vitamins, glucose and bovine albumin [13] and is a medium for culturing the spirochete *B. burgdorferi*. The concentration of inactivated (56 °C, 30 min) rabbit serum (Sigma R7136) or fetal calf (cat. no. 14-701 E; Bio Whittaker Boehringer Ingelheim Bioproducts

Partnership, Verviers, Belgium) serum in the BSK-H medium was 6% and was free of antibodies against *B. burgdorferi*. All culture media had been sterile filtered by the manufacturing company (Sigma) ensuring both sterility and the absence of mammalian cells from serum. In addition, we filtered the media with a 0.2 µm filter (Schleicher & Schuell FP 030/2, Dassel, Germany) to remove small particles which may resemble cysts in the microscope. All cultures were incubated in sterile 5 ml closed tubes (Nalgene cryovial; Nalge, Rotherwa, UK). BSK-H medium supplemented with rabbit serum was incubated at 30 °C and BSK-H medium supplemented with calf serum at 22 °C. After 2 weeks of cultivation the tubes were centrifuged at 2,770 g for 30 min. To a mixture consisting of the sediment and 0.5 ml of the supernatant, 4 ml of fresh medium was added. For cultures incubated at 30 °C this process was continued in cycles of 2 weeks until an age of 3 months was reached and then every month until 14-18 months. For the cultivation medium which was incubated at 22 °C the same procedure was performed every 1-3 months.

Microscopic Examination of Cultures and CSF

All sediments were examined using dark field microscopy (DF) (200-800×) and interference contrast microscopy (ICM) (800-2,000×) (Zeiss Axiophot; Carl Zeiss, Oberkochen, Germany) to determine whether any bacteria or cysts were present.

Acridine Orange Staining (AO)

An air-dried and heat-fixed sediment of cultured CSF (produced in the same manner as above) was incubated with acridine orange (50 mg/l in phosphate buffer, pH 6.4) for 4 minutes on a glass slide. Slides were subsequently rinsed in distilled water, air-dried and examined in the UV microscope (400-1,200×).

Transmission Electron Microscopy (TEM)

The CSF cultures were examined by TEM after 4-7 months of incubation in BSK-H medium at 22 °C.

The examination by TEM was performed according to the following procedure. The culture was centrifuged at 14,000 × g for 20 min. The medium was removed and replaced with 2% glutaraldehyde in 0.2M cacodylate buffer (pH 7.3) and the sediment was fixed for 2 h. The sediment was post-fixed in 1% osmium tetroxide in 0.2 M cacodylate buffer for 2 h. The pellet was dehydrated, infiltrated and embedded in conventional epoxy resin (LX-112; Ladd, Burlington, VT, USA) by a method described previously [14, 15]. Ul-

Table 1
Morphological and biochemical parameters in MS patients and controls.

Test procedure	EM pat.	Control patients				Multiple sclerosis patients										P-value
		1	2	3	4	1	2	3	4	5	6	7	8	9	10	
Cysts by TEM	+	-	-	-	-	+	+	+	+	+	+	+	+	+	+	0.001
Cysts by DF (preculture)	+	-	-	-	-	+	+	+	ND	-	+	+	+	+	+	0.007
Cysts by AO	+	-	-	-	-	+	+	+	+	+	+	+	+	+	+	0.001
IgG (x 10 ⁻³) g/l	85	20	11	15	15	58	58	60	60	34	209	35	73	38	73	
IgG index	+	-	-	-	-	+	+	+	+	-	+	-	+	-	+	0.070
IgG index	-	-	-	-	-	+	+	+	+	+	+	+	+	+	+	0.001

Normal value for IgG concentration < 40 x 10⁻³ g/l; normal value for IgG index: 0.3-0.6; + : above normal; - : within normal range; TEM: transmission electron microscopy; DF: dark field microscopy; AO: acridine orange staining; EM pat.: patient with erythema mgrans; ND: not done

trathin sections were cut with a diamond knife (Jumdi; Juniper ultra Micro, Stockholm, Sweden) on an ultramicrotome (LKB 2088 Ultratome V) and mounted on 200 mesh copper grids. The sections were stained with 5% uranyl acetate in 30% ethanol for 20 min and with Reynolds lead citrate for 5 min. The sections were examined in a Jeol 1200 EX electron microscope to identify interesting structures.

The CSF samples were also processed for immunoelectron microscopy. The specimens were fixed in 4% paraformaldehyde in phosphate buffer pH 7.3 and the embedding was performed with LR-White using a method described previously [16]. After blocking nonspecific labeling [17], immunogold labeling was performed by applying a primary antibody against spirochetes (polyclonal anti-*Borrelia* with known reactivity to other *Borrelia* (cat. no: OWYH, Dade Behring, Marburg, Germany), dilution 1 : 2048 in 10% BSA, overnight incubation at 4 °C. The secondary immunoreagent, antibodies coupled to 10 nm colloidal gold particles (goat anti-rabbit IgG, Auroprobe EM Gar G10, Amersham, Little Chalfont, Bucks, England), was diluted 1 : 50 in 3% BSA, and incubated 75 min at 22 °C. After immunolabeling, the sections were stained with uranyl acetate and lead citrate and examined in the electron microscope as stated above.

Fisher's exact test was applied for the statistical comparison of the occurrence of cysts in MS patients and controls.

PCR

PCR was performed for the CSF from all patients using standard primers for the *OspA* gene of *B. burgdorferi*.

Analysis of IgG

Measurements of IgG in the CSF and serum were performed at the clinical chemistry laboratory, Vestfold Sentralsykehus, Tønsberg, Norway, according to established methods.

The IgG index was calculated automatically using the formula

$$\text{IgG index} = \frac{(\text{IgG in CSF}) \times (\text{albumin in serum})}{(\text{IgG in serum}) \times (\text{albumin in CSF})}$$

Results

The main results are given in table 1. Cystic structures were observed in all the CSF samples from the MS patients. No cysts were detected in the CSF of any of the four controls by any method used. Cysts were detected by DF before culturing in eight of the MS CSF samples ($p < 0.007$) and in all the MS patients by TEM and AO ($p = 0.001$). AO and TEM were performed only after culturing. Cysts were also detected with all the methods in the CSF of the patient who had a history of erythema migrans.

Culturing

From the CSF of two MS patients, spirochete-like structures emerged after 5–7 months incubation and were visualized by DF and TEM (Figure 1). None of these structures could be cultivated on blood or chocolate agar plates incubated at 35 °C in 5% CO₂, microaerobic or anaerobic atmosphere for 5 days.

DF, ICM, and AO

By direct DF (Figure 2), ICM microscopy (after centrifugation) and AO, single cysts (1–5 µm) and cysts in clusters



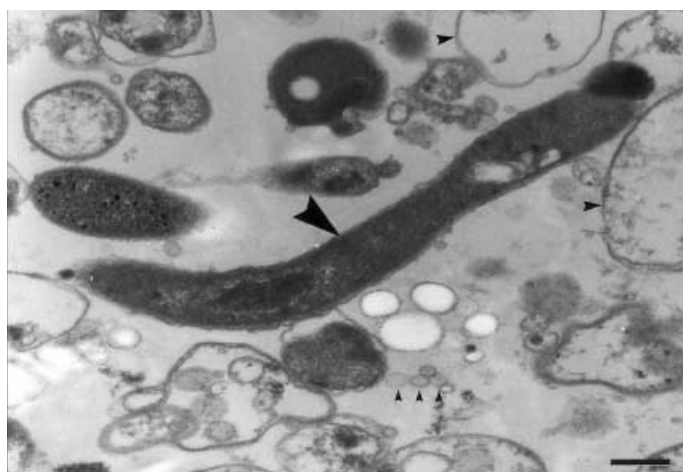

Figure 1. Curved spirochete-like bacteria (large arrow) have emerged after cultivating CSF in BSK-H medium. Cystic forms (medium size arrows) and blebs (small arrows) are also present. TEM. Bar = 500 nm.



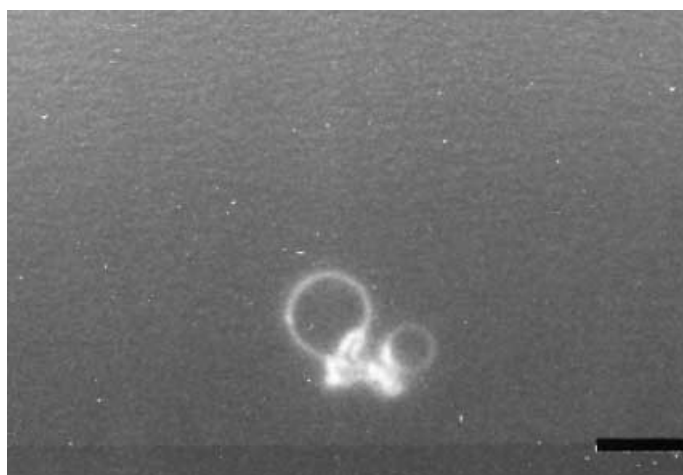

Figure 2. Cysts from an MS patient examined by DF. Bar = 5 µm.

were observed, some of which had core structures. When DF was performed before the culturing process relatively few cysts were observed, while the concentration of cysts was much higher after cultivation.

TEM

TEM revealed cystic structures in the spinal fluids of all MS patients and the patient with a history of erythema migrans (Figure 3). As seen in Figure 4, we observed cystic structures that were intensely immunolabeled with a polyclonal antispirochetal antiserum along the cell envelope. This antiserum was produced against *B. burgdorferi*, but is also known to react with other spirochetes (*Treponema pallidum*, *Borrelia hermsii* and *Borrelia parkerii*).

PCR

All CSFs gave a negative PCR-result with primers for the *OspA* gene of *B. burgdorferi*. The corresponding PCR for known spirochetal forms of *B. burgdorferi* was positive.

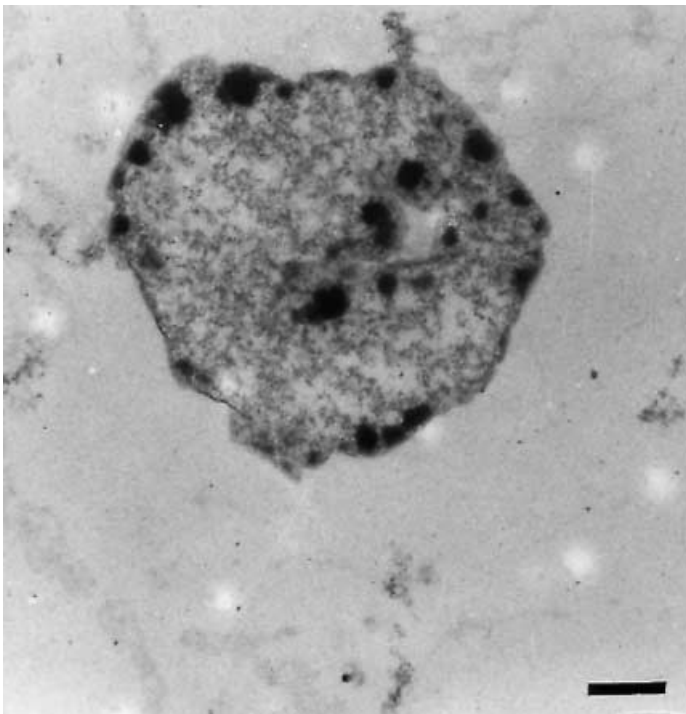

Figure 3. Cysts from an MS patient observed in the electron microscope. The cyst is filled with biological substances and some pycnotic structures. TEM. Bar = 500 nm.

Discussion

Cysts were significantly associated with MS patients using each of the three different methods. This multi-method approach strengthens the association between CSF cysts and MS in a well-defined coastal area of southern Norway. There are two possible explanations for the association between MS and CSF cysts: the cystic structures are either the agents causing MS or they have appeared in the CSF as a consequence of MS.

The positive reaction with antispirochetal antiserum, the similarity of the cystic structures with cystic forms of spirochetes and the similarities between the cysts in the erythema migrans patient and the MS patients suggest that the patients were infected with a spirochete. The appearance of rod-like, slightly curved bacteria and spirochetes after culturing two of the CSF samples in BSK-H medium suggests the same. Spirochetes may vary in appearance and may sometimes emerge as rod-like structures [18]. The fact that only two spinal fluids gave rise to spirochete-like structures after culturing may be caused by the fact that cystic forms of spirochetes may often be difficult to convert to normal bacteria [11] and the BSK-H medium is not necessarily optimal for this possible unknown spirochete.

It could be argued that the damage which MS caused in the brains of the patients had made them more vulnerable to spirochetal infection. But this does not seem a probable explanation, since all the MS patients had these cystic structures in their CSF. Other researchers have proposed that spirochetes could be the agents responsible for MS [5,



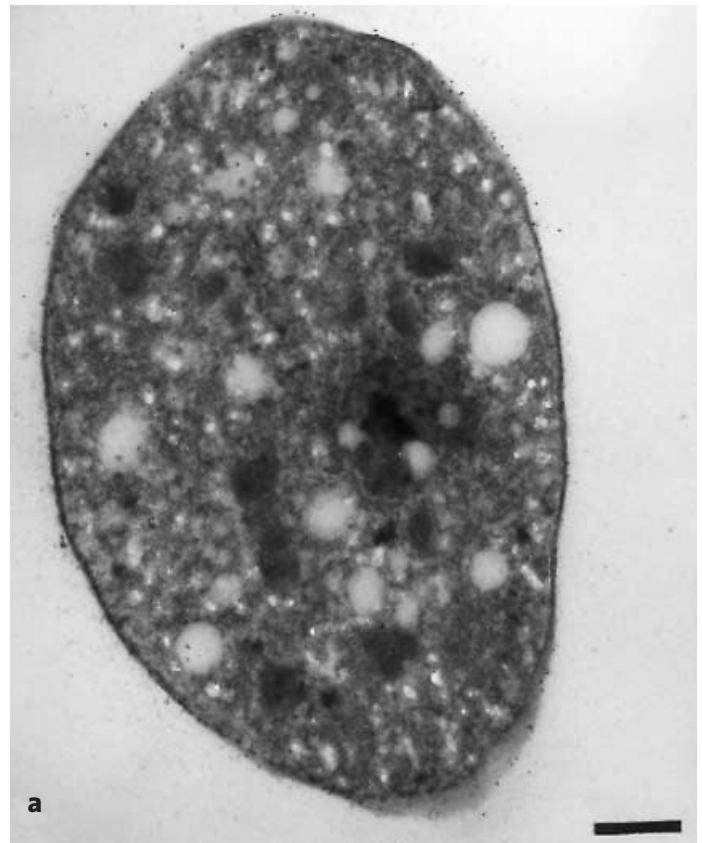

Figure 4a. A cyst from an MS patient which is immunogold labeled with anti-*Borrelia*. There is distinct and specific immunolabeling along the envelope of the cyst. TEM. Bar = 500 nm.

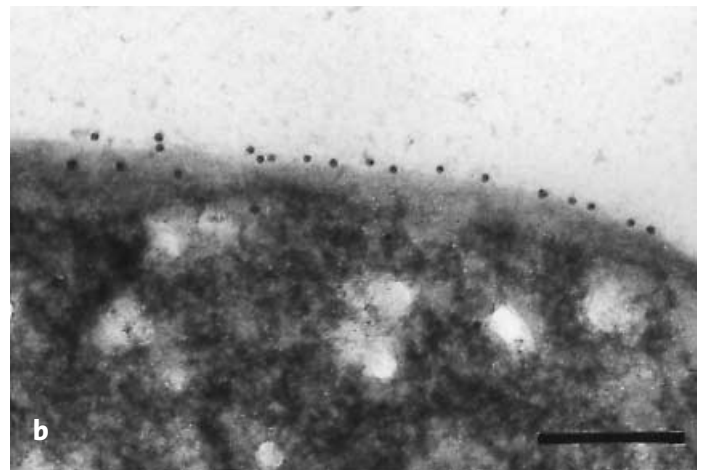

Figure 4b. Larger magnification of the envelope of the cyst to illustrate the immunogold labeling. TEM. Bar = 200 nm.

6, 8, 9]. For instance, *Steiner* [6] found spirochetes and granular bodies in brain autopsies of MS patients. These were proposed to belong to the genus *Borrelia* and were named *Spirochaeta myelophthora* [6].

We previously studied spirochetes (*B. burgdorferi*) that have converted from spirochetes to cystic forms in CSF *in vitro* using the same methods as mentioned above [11]. With

all these methods used in this study (TEM, AO, DF), the cystic structures observed in the CSF of the MS patients are morphologically similar to cystic forms of spirochetes. We found that cysts which are produced by inoculating *B. burgdorferi* in CSF at 37 °C can be PCR negative using conventional DNA extraction and OspA primers (unpublished observation). This is either because the cyst wall inhibits the entrance to the genome or because the genomes of spirochetes have been changed. We have also to keep in mind that PCR detection of *B. burgdorferi* spirochetes often may give false-negative results [19].

The positive IgG index associated with MS in our patient cohort proves that the patients had an active inflammatory process in the CNS (Table 1). Inflammatory processes in the brain and spinal cord of virtually any cause are usually less intense than inflammation in peripheral tissues and some microbiological agents, including spirochetes, provoke a very gentle inflammatory response [20, 21]. Considering the nature of MS, this disease could very well be a chronic infection and the clinical picture of MS has repeatedly been confused with neuroborreliosis [22–26]. Therefore, we have both microbiological and some clinical support for the hypothesis that the cystic structures found in the CSF of the MS patients may originate from spirochetes which could be the causative agents of MS.

Considering the negative PCR for *B. burgdorferi*, the search for the etiology of MS should continue within the family of spirochetes. This study will encourage the efforts to identify the etiology of MS in different parts of the world and in larger patient cohorts.

Acknowledgments

We would like to thank Rolf Korneliussen and Frank Rørstad, Vestfold Sentralsykehus, Norway, for excellent technical assistance. The PCR analysis was performed by Andrew Jenkins PhD, A/S Telelab, Skien, Norway.

References

- Challoner PB, Smith KT, Parker JD, MacLeod DL, Coulter SN, Rose TM, Schultz ER: Plaque associated expression of human herpesvirus 6 in multiple sclerosis. *Proc Natl Acad Sci* 1995; 92: 7440–7444.
- Reiber H, Ungefehr S, Jacobi C: The intrathecal, polyspecific and oligoclonal immune response in multiple sclerosis. *Mult Scler* 1998; 4: 111–117.
- Sriram S, Stratton CW, Yao SY, Tharp A, Ding L, Bannan JD, Michell WM: *Chlamydia pneumoniae* infection of the central nervous system in multiple sclerosis. *Ann Neurol* 1999; 46: 6–14.
- Weiner HL: A 21 point unifying hypothesis on the etiology and treatment of multiple sclerosis. *Can J Neurol Sci* 1998; 25: 93–101.
- Marshall V: Multiple sclerosis is a chronic central nervous system infection by a spirochetal agent. *Med Hypoth* 1988; 25: 89–92.
- Steiner G: Morphology of *Spirochaeta myelophthora* in MS. *J Neuropathol Exp Neurol* 1954; 13: 221–229.
- Adams DK, Blacklock WS, M'Cluskie JAW: Spirochaetes in ventricular fluid of monkeys inoculated from cases of disseminated sclerosis. *J Path Bacteriol* 1925; 28: 117–118.
- Gay D, Dick G: Is multiple sclerosis caused by an oral spirochaete? *Lancet* 1986; 12: 75–77.
- Gay D, Dick G, Upton G: Multiple sclerosis associated with sinusitis: case-controlled study in general practice. *Lancet* 1986; 12: 815–819.
- Matyszak MK: Inflammation in the balance between immunological privilege and immune responses. *Prog Neurobiol* 1998; 56: 19–35.
- Brorson Ø, Brorson SH: In vitro conversion of *Borrelia burgdorferi* to cystic forms in spinal fluid and transformation to mobile spirochetes by incubation in BSK-H medium. *Infection* 1998; 26: 144–150.
- Poser CM, Paty DW, Scheinberg L, McDonald WI, Davis FA, Ebers GC, Johnson KP, Sibley WA, Silberberg DA, Tourtellotte WW: New diagnostic criteria for multiple sclerosis: guidelines for research protocols. *Ann Neurol* 1983; 13: 227–231.
- Pollack RJ, Telford SR, Spielman A: Standardization of medium for culturing Lyme disease spirochetes. *J Clin Microbiol* 1993; 31: 1251–1255.
- Brorson SH, Skjørten F: Mechanism for antigen detection on deplasticized epoxy sections. *Micron* 1995; 26: 301–310.
- Brorson SH, Strøm EH, Skjørten F: Immunoelectron microscopy on epoxy sections without deplasticizing to detect glomerular immunoglobulin and complement deposits in renal diseases. *APMIS* 1997; 105: 139–149.
- Brorson SH: The combination of high-accelerator epoxy resin and antigen retrieval to obtain more intense immunolabeling on epoxy sections than on LR-White section for large proteins. *Micron* 1998; 29: 89–95.
- Brorson SH: Bovine serum albumin (BSA) as a reagent against non-specific immunogold labeling on LR-White and epoxy resin. *Micron* 1997; 28: 189–195.
- Aberer E, Kersten A, Klade H, Poitschek C, Jurecka W: Heterogeneity of *Borrelia burgdorferi* in the skin. *Am J Dermatopathol* 1996; 18: 571–579.
- Wallach FR, Forni AL, Hariprashad J, Stoeckle MY, Steinberg CR, Fisher L, Malawista SE, Murray HW: Circulating *Borrelia burgdorferi* in patients with acute Lyme disease: results of blood cultures and serum DNA analysis. *J Infect Dis* 1993; 168: 1541–1543.
- Pfister HW, Preac-Mursic V, Wilske B, Einhaupl KM, Weinberger K: Latent Lyme neuroborreliosis: presence of *Borrelia burgdorferi* in the cerebrospinal fluid without concurrent inflammatory signs. *Neurology* 1989; 39: 1118–1120.
- Logigian LE, Kaplan RF, Steere AC: Chronic neurologic manifestations in Lyme disease. *N Engl J Med* 1990; 323: 1438–1444.
- Fallon BA, Kochevar JM, Gaito A, Nields JA: The underdiagnosis of neuropsychiatric Lyme disease in children and adults. *Psychiatr Clin North Am* 1998; 21: 693–703.
- Liegner KB, Duray P, Agricola M, Rosenkilde C, Yannuzzi LA, Ziska M, Tilton RC, Hulinska D, Hubbard J, Fallon BA: Lyme disease and the clinical spectrum of antibiotic responsive chronic meningoencephalomyelitis. *J Spirochetal Tick-borne Dis* 1997; 4: 61–73.
- Keller TL, Halperin JJ, Whitman M: PCR detection of *Borrelia burgdorferi* DNA in cerebrospinal fluid of Lyme neuroborreliosis patients. *Neurology* 1992; 42: 32–42.
- Coyle PK, Deng Z, Schutzer SE, Belman AL, Benach J, Krupp LB, Luft B: Detection of *Borrelia burgdorferi* antigens in cerebrospinal fluid. *Neurology* 1993; 43: 1093–1097.
- Tylewska-Wierzbanska S, Chmielewski T: The isolation of *Borrelia burgdorferi* spirochetes from clinical material in cell line cultures. *Zbl Bakt* 1997; 286: 363–370.